DEPARTMENT OF OTORHINOLARYNGOLOGY

INTERESTING CASE – RHINOSPORIDIOSIS

PREOPERATIVE PICTURE:

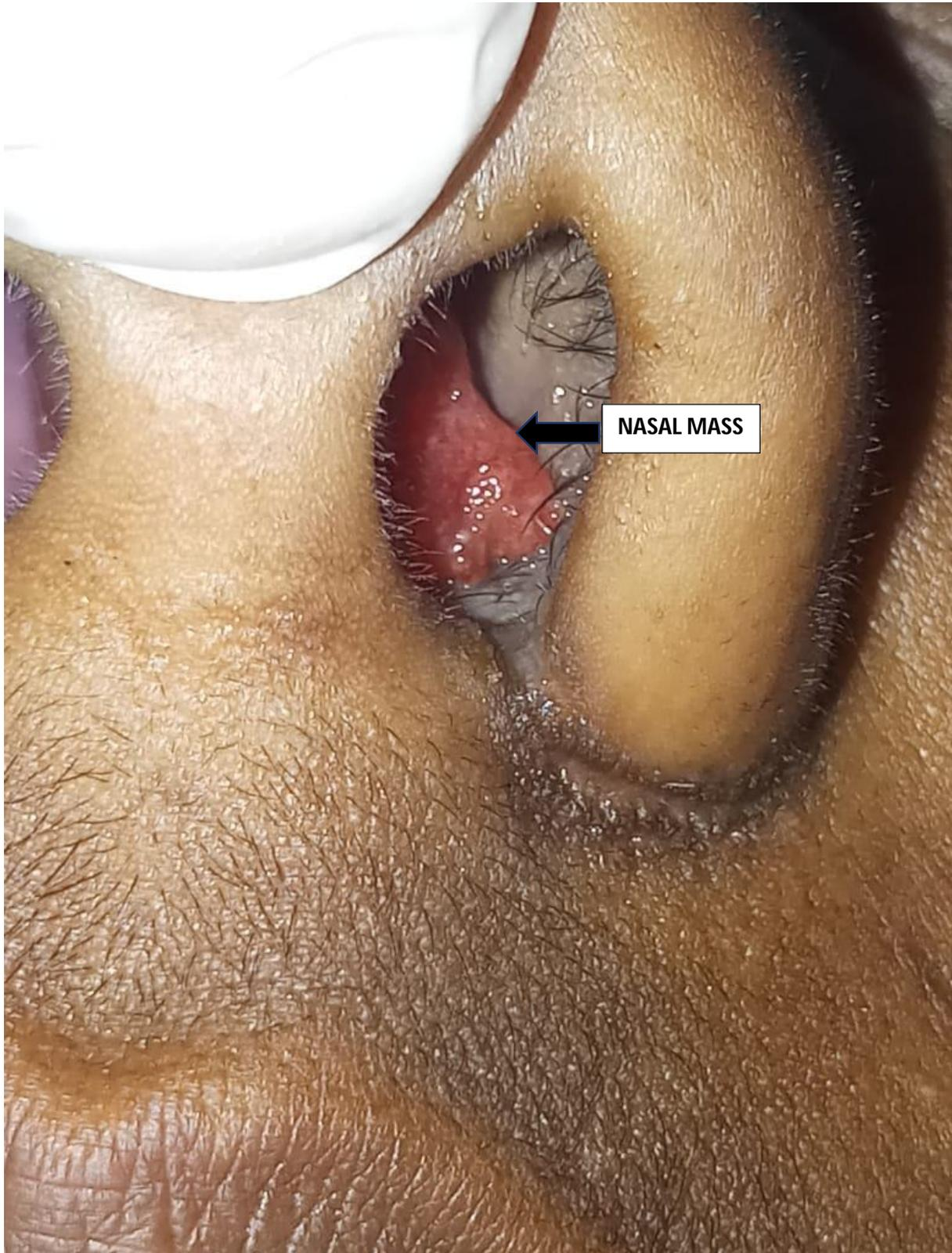

INTRAOPERATIVE PICTURE:





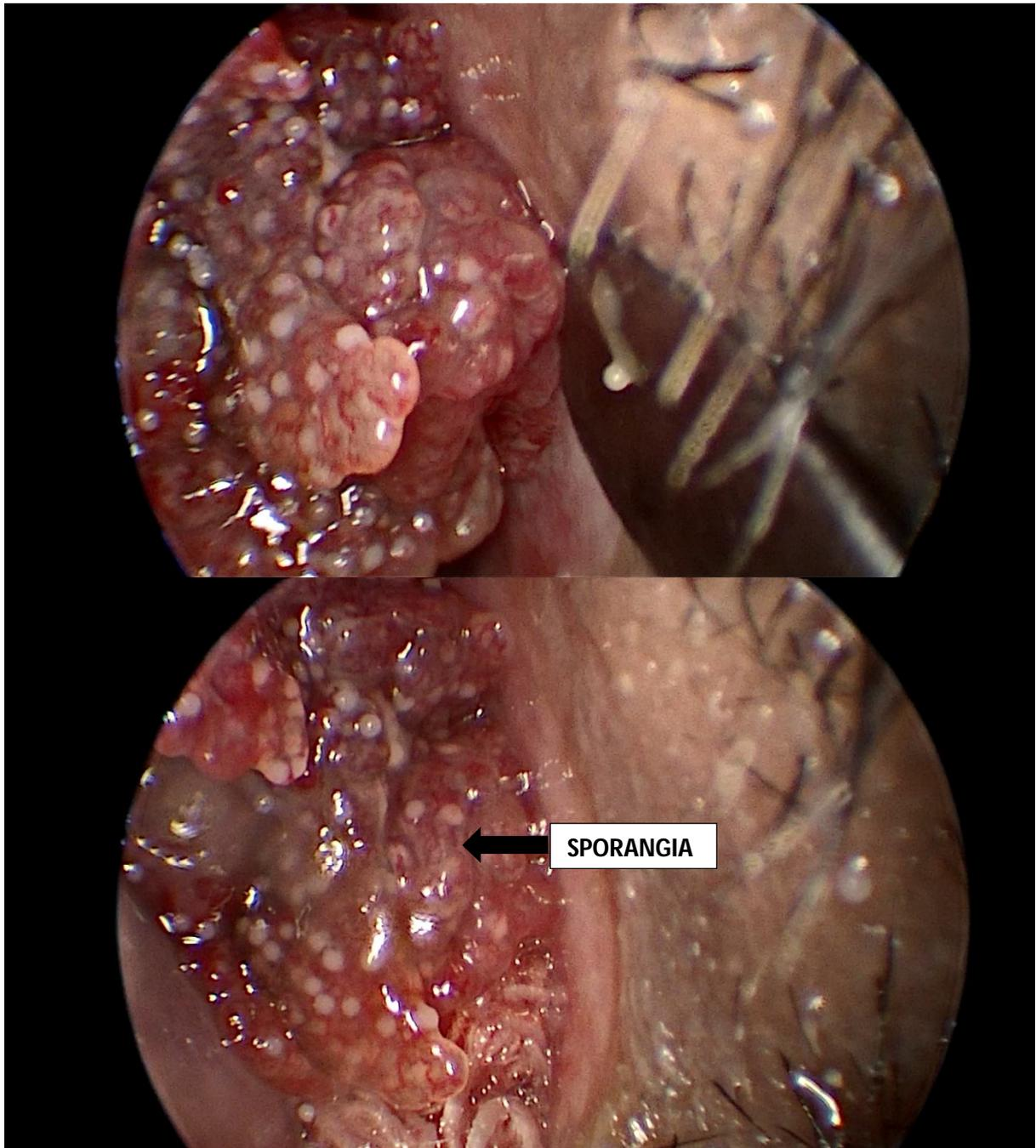

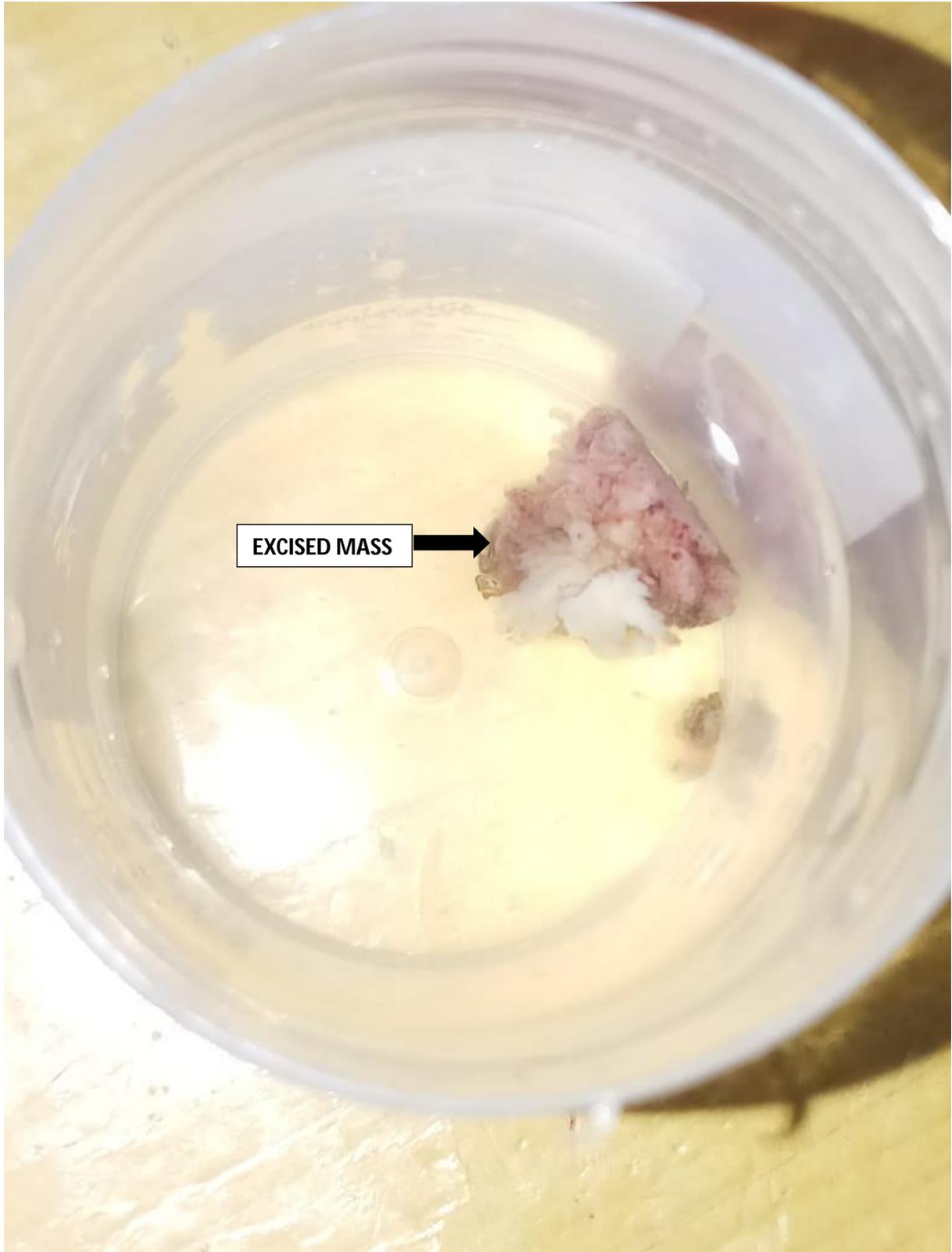

POSTOPERATIVE PICTURE:



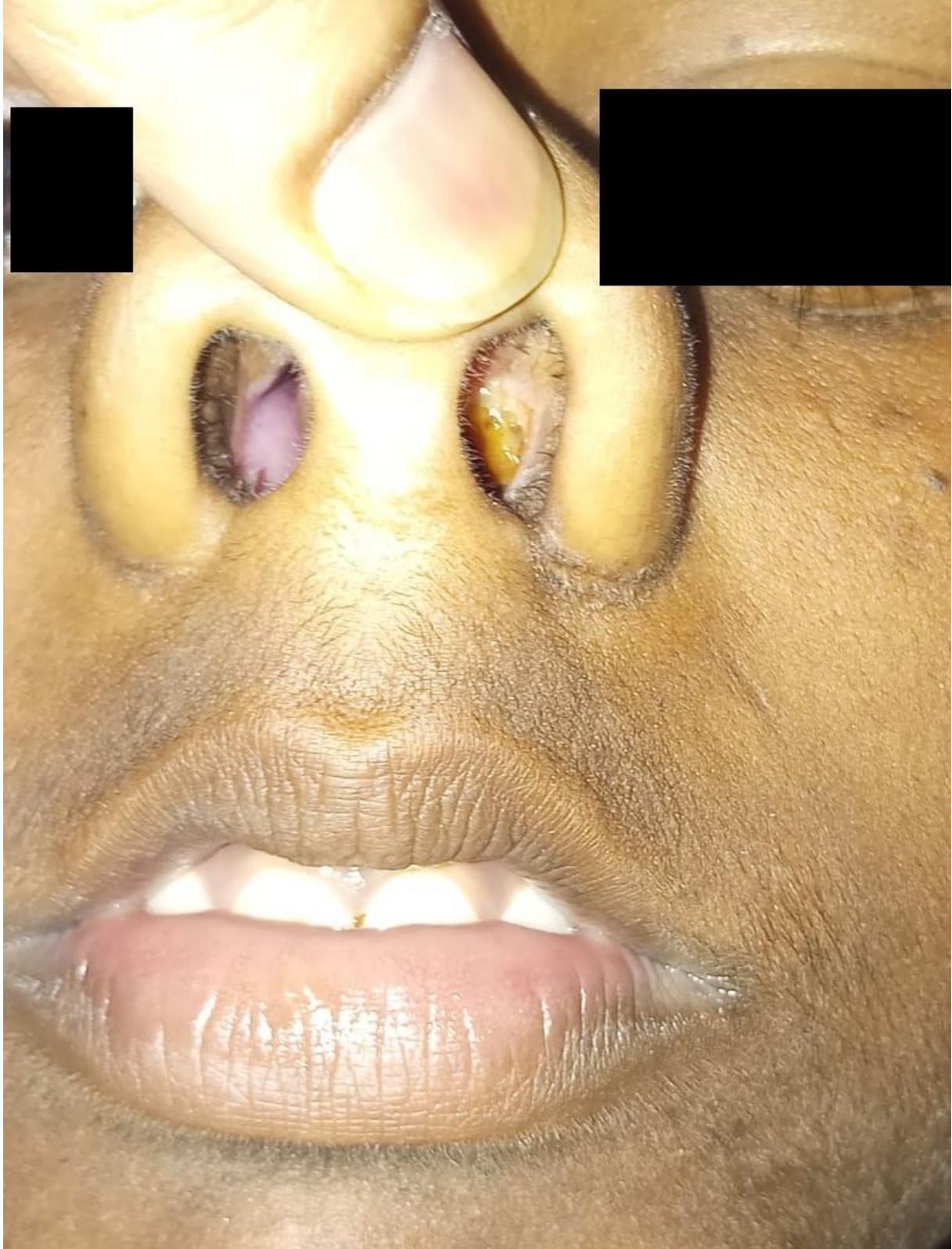

A case of nasal mass for evaluation, patient underwent excision biopsy. Histopathology examination revealed Rhinosporidiosis.